Article

Cardiovascular Effects of the BNT162b2 mRNA COVID-19 Vaccine in Adolescents

Suyanee Mansanguan¹, Prakaykaew Charunwatthana², Watcharapong Piyaphanee², Wilanee Dechkhajorn³, Akkapon Poolcharoen⁴ and Chayasin Mansanguan^{2*}

¹Bhumibol Adulyadej Hospital, Bangkok, Thailand

²Department of Clinical Tropical Medicine, Faculty of Tropical Medicine, Mahidol University, Bangkok, Thailand

³ Department of Tropical Pathology, Faculty of Tropical Medicine, Mahidol University, Bangkok, Thailand

⁴Samitivej Srinakarin Hospital, Bangkok, Thailand

* Correspondence: chayasin.man@mahidol.ac.th (CM)

Abstract: This study focuses on cardiovascular effects, particularly myocarditis and pericarditis events, after BNT162b2 mRNA COVID-19 vaccine injection in Thai adolescents. This prospective cohort study enrolled students from two schools aged 13–18 years who received the second dose of the BNT162b2 mRNA COVID-19 vaccine. Data including demographics, symptoms, vital signs, ECG, echocardiography and cardiac enzymes were collected at baseline, Day 3, Day 7, and Day 14 (optional) using case record forms.We enrolled 314 participants; of these, 13 participants were lost to follow up, leaving 301 participants for analysis. The most common cardiovascular effects were tachycardia (7.64%), shortness of breath (6.64%), palpitation (4.32%), chest pain (4.32%), and hypertension (3.99%). Seven participants (2.33%) exhibited at least one elevated cardiac biomarker or positive lab assessments. Cardiovascular effects were found in 29.24% of patients, ranging from tachycardia, palpitation, and myopericarditis. Myopericarditis was confirmed in one patient after vaccination. Two patients had suspected pericarditis and four patients had suspected subclinical myocarditis. Conclusion: Cardiovascular effects in adolescents after BNT162b2 mRNA COVID-19 vaccination included tachycardia, palpitation, and myocarditis. The clinical presentation of myopericarditis after vaccination was usually mild, with all cases fully recovering within 14 days. Hence, adolescents receiving mRNA vaccines should be moni-

Clinical Trial Registration: NCT05288231

Keywords: BNT162b2 mRNA COVID-19 vaccine; COVID-19 vaccine; cardiovascular effects; myocarditis; adolescents; Thailand

1. Introduction

tored for side effects.

In December 2020, the US Food and Drug Administration (FDA) issued an Emergency Use Authorization (EUA) for the Pfizer-BioNTech mRNA vaccine (BNT162b2) for the prevention of COVID-19 disease. Clinical trials have revealed that the vaccine's efficacy is 95% and its safety profile is good, similar to that of other vaccines [1-4]. Systemic reactions to the vaccine, which were usually mild and transient, have been reported more commonly among the younger population and more often after the second dose [1-2,5].

Historically, postvaccination myocarditis has been reported as a rare adverse event after vaccinations, especially smallpox vaccination [4], influenza and hepatitis B, among others. In the general population, myocarditis is diagnosed in approximately 10–20 individuals per 100,000 per year [6], and occurs more commonly and at younger ages in males than females [7]. The highest

<u>()</u>

reported incidence of myocarditis from vaccination occurred after a second dose of mRNA COVID-19 vaccine, and mostly among young men [8-10]. Most of these cases developed symptoms within the first week, typically 2–4 days post-vaccination. The prognosis for myocarditis patients varies according to etiology [11]. In the pre-COVID-19 era (1990-2018), among 620,195 reports filed in the Vaccine Adverse Event Reporting System (VAERS), 0.1% were attributable to myopericarditis; of these myopericarditis reports, 79% were in males [12]. However, VAERS is primarily a safety signal detection and hypothesis-generating system, and cannot be used to determine whether the vaccine caused the adverse events [13].

Recently, a Centers for Disease Control and Prevention (CDC) advisory committee on immunization practices identified a likely association between the 2 COVID-19 mRNA vaccines from Pfizer-BioNTech and Moderna, and cases of myocarditis and pericarditis [14-16]. For the cardiovascular system, 4863 adverse events were reported among patients who received the BNT162b2 mRNA COVID-19 vaccine. Common findings observed with vaccines under study were tachycardia (16.41%), flushing (12.17%), increased heart rate (9.03%), hypertension (5.82%), and hypotension (3.6%) [13]. Although cardiovascular events have been reported with the COVID-19 vaccine, causality has yet to be established, because such cardiovascular adverse events are also common among the general public who do not receive the intervention [13]. Conducted during the implementation of the national Thai vaccination campaigns for adolescents, this study sought to characterize, classify, and evaluate the dynamics of cardiac function and electrocardiographic (ECG) abnormalities post BNT162b2 mRNA COVID-19 vaccination to understand and identify cardiovascular effects that may predict cardiac complication by serial echocardiographic studies, ECG, and cardiac biomarkers for the early detection of subclinical myocarditis cases.

2. Materials and Methods

2.1. Study design

This prospective cohort study focused on adolescent students from Kong Thabbok Upatham Changkol Kho So Tho Bo School and Wachirathamsatit School who received a second dose of the BNT162b2 mRNA COVID-19 vaccine. The study included subjects who were: (1) aged 13–18 years; (2) male or female; and (3) had received the first dose of the BNT162b2 mRNA COVID-19 vaccine without serious adverse event. Patients who had a history of cardiomyopathy, tuberculous pericarditis or constrictive pericarditis and severe allergic reaction to the COVID-19 vaccine were excluded from the study. Laboratory tests included cardiac biomarkers (troponin-T, creatine kinase-myocardial band (CK-MB)), ECG, and echocardiography at three clinical visits (Baseline, Day 3, Day 7 and Day 14 (optional for subjects with cardiac manifestation)) after receiving the second dose of the BNT162b2 mRNA COVID-19 vaccine. Participant data, including demographic data, clinical presentation, and laboratory findings, were recorded in a pre-defined case record form.

Potential subjects at Kong Thabbok Upatham Changkol Kho So Tho Bo School and Wachirathamsatit School were informed about the study by invitation letter, followed by an online meeting for parents and students to consider enrollment in the study. Informed consent documents were provided for interested parents to bring to the team investigator at enrollment. Enrollment was conducted from November 3 to December 7, 2021.

2.2. Diary card

All participants received a diary card to record cardiac symptoms, such as chest pain or palpitations. Participants who developed cardiovascular effects or side effects from the vaccine could telephone the principal investigator and be transferred by phone to the medical team at the Hospital for Tropical Diseases for assessment. If the participant developed abnormal ECG, echocardiographic findings, or increased cardiac enzymes, the principal investigator scheduled patients for follow-up per protocol and for Day 14 lab assessments.

2.3. Definition of cardiac manifestation

In this study, cardiac manifestation was defined as one or more of the following:

- 1. Hypertension/hypotension
- 2. Tachycardia/bradycardia
- 3. Palpitation
- 4. Bundle branch block
- 5. Abnormal ECG or abnormal rhythm or ECG change
- 6. Diastolic dysfunction
- 7. Decreased ejection fraction
- 8. Elevation in at least one cardiac biomarker (troponin-T, CK-MB)/myocarditis
- 9. Chest pain/pericarditis
- 10. Dyspnea/orthopnea
- 11. Shock/cardiogenic shock

2.4. Definition of myocarditis [17]

The diagnostic criteria for myocarditis were classified as either probable cases or confirmed cases. Myocarditis patients were those with the presence or worsening of more than one of the following clinical symptoms: 1) chest pain, pressure, or discomfort; 2) dyspnea, shortness of breath or pain with breathing; 3) palpitation; or 4) syncope and more than one new finding of: a) troponin level above upper normal limit of normal; b) abnormal ECG or rhythm monitoring consistent with myocarditis; c) abnormal cardiac function or wall motion on echocardiography; d) Cardiac Magnetic Resonance Imaging (cMRI) findings consistent with myocarditis and no identifiable cause of the symptoms and findings.

2.5. Definition of pericarditis [17]

The diagnostic criteria for pericarditis included the new presence or worsening of more than two of the following clinical features: 1) acute chest pain; 2) pericardial rub on exam; 3) new ST-segment elevation or PR-segment depression on ECG; and 4) pericardial effusion on echocardiography or cMRI.

2.6. Cardiac enzymes

High-sensitivity cardiac troponin-T assay (HS-cTnT) and CK-MB isoenzyme levels were determined for all participants at baseline, and on Day 3, Day 7 and Day 14 (optional) after the second dose vaccination. HS-cTnT was measured using the Elecsys troponin-T hs assay (Roche Diagnostics, Mannheim, Germany); serum levels > 14 ng/L were considered elevated. CK-MB was also measured by electrochemiluminescence immunoassay with Elecsys CK-MB (Roche Diagnostics, Mannheim, Germany); serum CK-MB levels > 6.22 ng/mL in males and >4.88 ng/mL in females were considered elevated. CRP levels > 5 mg/L were considered elevated. ESR > 20 mm/hr were considered elevated. All tests during the study were performed by hospital technicians.

2.7. Echocardiography protocol

Echocardiograms during the examination were recorded using the Vivid E9 ultrasound platform (GE Healthcare, Chicago, IL, USA). All echocardiographic images were recorded and reviewed by two cardiologists. Routine two-dimensional echocardiograms and color-flow Doppler images were obtained in the standard parasternal long axis view, subcostal view, and apical four-chamber views. The left ventricular walls and dimensions were measured in accordance with the guidelines of the American Society of Cardiology. Transmitral pulsed-wave Doppler velocities (peak E- and A-wave velocities) were measured in the apical four-chamber view with the sample volume positioned at the mitral valve.

Pericardial effusion and other anatomical and functional findings were recorded when present. Echocardiographic studies were performed at baseline, and on Day 3, Day 7 and Day 14 (optional) after the second BNT162b2 mRNA COVID-19 vaccine dose.

2.8. Sample size calculation

To calculate estimated sample size, we used the estimated prevalence described in a previous study, where the incidence of cardiac manifestation among patients who received COVID-19 vaccine was found to be 4.6% [18]. Based on a population size of 1000 students after the first BNT162b2 mRNA COVID-19 vaccine dose, a minimum sample size of 297 was calculated to be sufficient for this study to determine cardiovascular effects, with an error of 2% at 95% confidence interval. We expected that 5% of patients could be lost to follow up or drop out before study end.

2.9. Statistical analysis

All data were analyzed using SPSS version 18 (IBM Corp., Armonk, NY, USA). Categorical variables were summarized and expressed as frequencies and percentages. Quantitative variables were presented as mean \pm SD. The Chi-square test or Fisher's exact test were used to assess differences between groups, as appropriate. For all analyses, *P* < 0.05 was considered statistically significant.

3. Results

A total of 314 participants were enrolled into the study; 13 of these were excluded from analysis, being lost to follow-up. The remaining 301 participants in the study made up the analysis set, as shown in Figure 1.

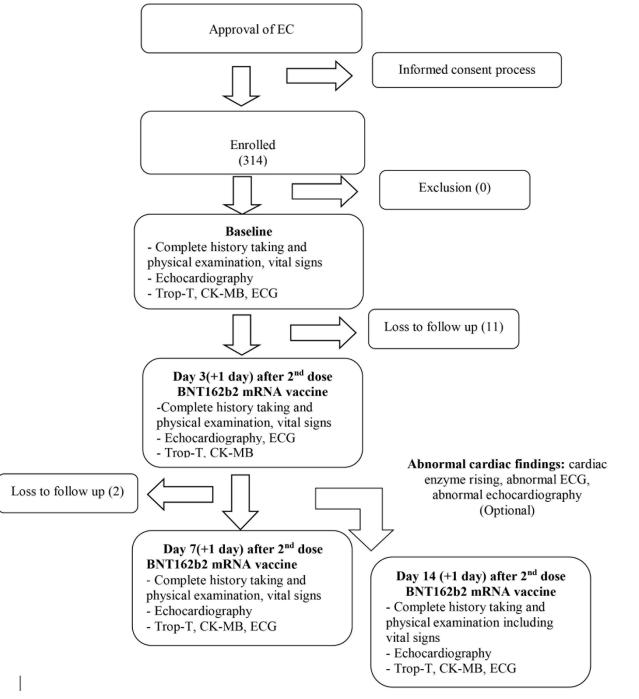

Figure 1. Study flow chart. CK-MB, creatine kinase-myocardial band; ECG, Electrocardiography; Trop-T, Troponin-T.

3.1. Characteristics of the study population

The mean age of the participants was 15 years (standard deviation (SD) 1.6 years; range 13–18 years). Of the 301 participants, 202 (67.1%) were male. All participants were healthy and without any abnormal symptoms before receiving the second dose of vaccine. The majority of the participants (257/301, 85.38%) had no underlying diseases. There were 44 participants with underlying medical conditions, including allergic rhinitis, asthma, thalassemia trait, and G6PD deficiency. There was no significant difference in clinical characteristics between the 13–15-year-old group and the older adolescents in this study cohort. The clinical characteristics of all 301 participants are shown in Table 1.

During the follow-up period, after receiving the second dose of vaccine, two patients were hospitalized and one patient was supervised in the ICU during hospitalization, mainly for observation of arrhythmia. The mean length of stay in the hospital was 4.5 days (range 2-7). None of the participants died, required mechanical ventilation, or required inotropic support.

Characteristic	Overall (n=301)) 13-15 y (<i>n</i> =207)	16-18 y (<i>n</i> =94)	<i>p</i> -value
Age, y	15 ± 1.6	14 ± 0.8	17 ± 0.7	-
BMI (kg/m²)	21 ± 5.0	20 ± 4.8	22 ± 5.2	.017
Male sex, <i>n</i> (%)	202 (67.1)	110 (53.1)	92 (97.9)	<.0001
Underlying disease <i>n</i> (%)	44 (14.6)	31 (15.0)	13 (13.8)	.795
Allergic rhinitis	24 (8.0)	17 (8.2)	7 (7.4)	.813
Asthma	7 (2.3)	5 (2.4)	2 (2.1)	.869
Thalassemia trait	5 (1.7)	3 (1.4)	2 (2.1)	.688
G6PD deficiency	4 (1.3)	3 (1.4)	1 (1.1)	.782
Attention deficit	1 (0.3)	1 (0.5)	0	.500
Epilepsy	1 (0.3)	1 (0.5)	0	.500
Migraine	1 (0.3)	1 (0.5)	0	.500
Thyrotoxicosis	1 (0.3)	0	1 (1.1)	.500
Symptoms, <i>n</i> (%)				
Fever	50 (16.6)	30 (14.5)	20 (21.3)	.093
Palpitation	12 (4.0)	10 (4.8)	2 (2.1)	.268
Chest pain	8 (2.7)	5 (2.4)	3 (3.2)	.699
Shortness of breath	19 (6.3)	16 (7.7)	3 (3.2)	.134
Headache	35 (11.6)	27 (13.0)	8 (8.5)	.257
Laboratory findings				
Troponin-T, ng/L	5.6 ± 2.5	5.4 ± 2.5	5.9 ± 2.5	.112
CK-MB ng/mL	1.4 ± 0.9	1.4 ± 0.9	1.5 ± 0.9	.473
Treatment and hospital course,				
NSAIDS, <i>n</i> (%)	3 (1.0)	1 (0.5)	2 (2.1)	.178
Hospitalization, n (%)	2 (0.7)	0	2 (2.1)	.035

Table 1. Clinical characteristics of the 301 adolescents after the second COVID-19vaccination.

*Statistically significant (Chi-square test) BMI, Body mass index; CK-MB, creatine kinase-myocardial band; NSAIDS, nonsteroidal anti-inflammatory drugs; Trop-T, Troponin-T.

1 (0.3)

0

.138

1(1.1)

3.2. Cardiovascular findings

ICU admission, n (%)

Cardiovascular adverse events observed during the study were tachycardia (7.64%), shortness of breath (6.64%), palpitation (4.32%), chest pain (4.32%), and hypertension (3.99%). Fifty-four patients had abnormal electrocardiograms (predominantly sinus tachycardia or sinus arrhythmia) after vaccination. All 54 of these patients had normal left ventricular ejection fraction. Three patients had minimal pericardial effusion. The cMRI revealed findings compatible with subacute myopericarditis (no evidence of myocardial edema with evidence of non-ischemic delayed enhancement at lateral wall and pericardial enhancement at inferolateral wall) in one patient who was diagnosed with myopericarditis, as shown in Figure 2A,2B,2C. In addition, follow-up cMRI 5 months later showed no evidence of myocardial edema, myocardial delayed enhancement or myocardial fibrosis. There is notable of resolved myocarditis, as shown in Figure2D,2E,2F. Incidental findings on echocardiography included a bicuspid aortic valve and a dilated coronary sinus from persistent left superior vena cava. Six patients had mitral valve prolapse, and six patients had hypertension (HTN). Three patients diagnosed with myopericarditis and pericarditis were treated with nonsteroidal anti-inflammatory drugs (NSAIDs) for 2 weeks with no residual symptoms and complete follow-up. The patients presenting with myopericarditis, subclinical myocarditis and pericarditis are shown in Table 2.

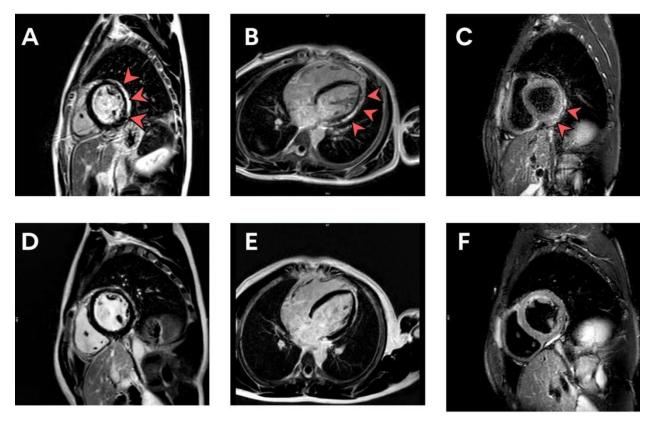

Figure 2. A-F, cMRI illustrating LGE in a patient with subacute myopericarditis at the time of diagnosis (A,B,C) and 5 months post-diagnosis (D,E,F). cMRI, Cardiac Magnetic Resonance Imaging; LGE, Late gadolinium enhancement.

Variable	Value
Presenting symptoms and signs-no./total no. (%)	
Chest pain	3/7 (42.86)
Chest discomfort	3/7 (42.86)
Pericardial effusion	3/7 (42.86)
Fever	4/7 (57.14)
Headache	2/7 (28.57)
Palpitation	1/7 (14.29)
Dyspnea	1/7 (14.29)
Vital signs on day of symptoms (Mean \pm SD)	
Temperature- °C	36.4 ± 0.4
Blood pressure- mmHg	
Systolic	114.9 ± 10.9
Diastolic	70.7 ± 7.8
Heart rate- beats/min	92.71 ± 21.3
Shock - no./total no. (%)	0/7 (0)
Electropandiographic findings no (total no (9/)	
Electrocardiographic findings-no./total no. (%) Normal	1/7 (1/ 20)
	1/7 (14.29)
Sinus rhythm with sinus arrhythmia	2/7 (28.57)
Diffuse ST elevation with PR depression	1/7 (14.29)
Sinus arrhythmia with PAC	1/7 (14.29)
Sinus tachycardia	1/7 (14.29)
Junctional escape rhythm	1/7 (14.29)
Laboratory values	
Elevated Troponin-T	5/7 (71.43)
Clinical course	
	4/7 (57.14)
Arrhythmia	
Arrhythmia ICU admission	1/7 (14.29)
	0/7 (0)
ICU admission	
ICU admission Need for inotrope or vasopressor	0/7 (0)

Table 2. Presentation with myopericarditis, subclinical myocarditis and pericarditis after second dose vaccination.

* Data are reported as percentage (%) and means ± standard deviations °C, the degree Celsius; NSAIDS, nonsteroidal anti-inflammatory drugs; PAC, premature atrial contraction.

3.3. Evaluation of patients with elevated biomarkers or positive lab assessments

Seven patients had elevated biomarkers or positive lab assessments. The most common presenting symptom was chest pain, followed by chest discomfort, fever, and headache. Three patients aged 13–18 years, who presented with chest pain and biomarker elevation, were evaluated; all three presented 24–48 hours after receiving the second dose of the vaccine. Four patients had no symptoms but elevated cTnT (peak level 15.44–38.68 ng/L; normal level <

14 ng/L). The characteristics of the patients with elevated biomarkers or positive lab assessments are shown in Table 3. All patients were male and had abnormal electrocardiograms, particularly sinus tachycardia. The clinical course was mild in all patients.

Table 3. Characteristic of patients with elevated level of biomarkers or positive lab assessments.

Demographic				Clinical presentation							Echocardiography							
Peal			Peak	Peak	CK-MB level (ng/mL)			Troponin-T (pg/mL)			LVEF%			Pericar-				
No. Age	Age (y)	e Sex	Classificatio n			1	2	3	4	1	2	3	4	1	2	3	4	dial effusion
1	16	Male	Myopericard itis	86.6	19	1.25	109.6	2.36	1.67	3.18	593	37.2	10.9	75.3	73.7	77.2	84.7	Yes
2	15	Male	Pericarditis	1.3	7	1.11	1.34	1.52	1.46	2.58	3.77	6.04	3.93	61.5	60.2	74.1	70.7	Yes
3	17	Male	Pericarditis	10.5	8	1.99	1.87	1.72	2.71	4.54	8.03	7.87	6.75	78.9	77.5	61.0	67.2	Yes
4	13	Male	Subclinical myocarditis	0.3	-	1.39	1.72	2.28	-	8.56	10.3	34.94	-	58.6	59.2	75.4	-	No
5	14	Male	Subclinical myocarditis	0.5	-	3.00	2.06	3.06	-	3.73	28.6	38.68	-	79.6	60.1	76.2	-	No
6	13	Male	Subclinical myocarditis	0.9	-	3.90	3.67	5.10	-	5.35	14.87	16.81	-	64.3	76.2	78.9	-	No
7	17	Male	Subclinical myocarditis	4.3	-	2.25	2.32	2.41	-	3.12	13.06	15.44	-	70.8	52.4	53.8	-	No

CRP, C-reactive protein; ESR, erythrocyte sedimentation rate; CK-MB, creatine kinase-myocardial band; LVEF, left ventricular ejection fraction.

3.4. Evaluation of patients developing abnormal ECG post-vaccination

After vaccination, ECG revealed that of the 301 patients, 247 (82.06%) had normal sinus rhythm, while an abnormal ECG finding was noted in 54 patients (17.94%) (Table 4). The most common abnormal ECG finding was sinus rhythm with sinus arrhythmia (7.31%), followed by sinus tachycardia (6.64%) and sinus bradycardia (1.33%). Of the two patients with abnormal rhythm, one had junctional escape rhythm, and one had ectopic atrial rhythm. Arrhythmia was observed as premature ventricular contractions in two patients (0.66%), and three (1%) had premature atrial contraction. One case (0.33%) had diffused ST elevation with PR depression.

 Table 4. Electrocardiographic finding after second dose vaccination.

Rhythm	Number (N = 301)
Normal sinus rhythm	247 (82.06%)
Sinus rhythm with sinus arrhythmia	22 (7.31%)
Sinus tachycardia	20 (6.64%)
Sinus bradycardia	4 (1.33%)
Premature atrial contraction (PAC)	3 (1%)
emature ventricular contraction (PVC)	2 (0.66%)
Junctional escape rhythm	1 (0.33%)
Ectopic atrial rhythm	1 (0.33%)
Diffuse ST elevation with PR depression	1 (0.33%)

* Data are reported as percentage (%).

PAC, Premature Atrial Contraction; PVC, Premature Ventricular Contraction.

3.5. Evaluation of patients with serial echocardiographic findings

All participants underwent a follow-up echocardiography examination at baseline, Day 3, Day 7, and Day 14 (optional). There were no significant differences between the echocardiographic findings by study day, as shown in Table 5.

	5		. ,						
Cardiac function	Day0	Day3	Day7	p-value D0 vs D3	p-value D0 vs D7	p-value D3 vs D7			
IVSD, mean ± SD	1.18±4.83	0.99±1.51	0.93±1.32	.508	.383	.596			
LVIDd, mean ± SD	4.43±3.22	4.34±3.02	4.81±5.02	.735	.209	.168			
LVPWd, mean ± SD	0.96±0.67	0.91±0.81	1.28±5.16	.431	.299	.234			
LVIDs, mean ± SD	2.64±1.65	2.85±2.82	2.60±0.5	.250	.730	.128			
LVEF, mean ± SD	68.68±9.27	68.21±9.18	68.30±8.56	.490	.585	.878			
MV flow E- wave velocity mean ± SD	99.32±18.77	98.98±20.47	99.93±21.05	.791	.773	.391			
MV flow A- wave velocity mean ± SD	53.37±16.10	52.39±15.39	51.23±16.18	.432	.046	.217			
MV annulus E-wave velocity, mean ± SD	2.11±1.28	2.03±0.63	2.06±1.18	.281	.632	.653			
e´, mean ± SD	0.12±0.05	0.13±0.10	0.18±0.55	.227	.097	.065			
E/e´, mean ± SD	8.33±2.63	8.22±2.03	9.29±8.27	.551	.277	.125			
a´, mean ± SD	0.08±0.06	0.08±0.04	0.16±0.79	.393	.201	.091			

Table 5. Comparison between cardiac function on day of baseline (D0), day 3 after the second vaccine dose (D3) and day 7 after the second vaccine dose (D7).

*Data are presented as means ± standard deviations. *p*-values correspond to paired *t* tests. a', late (atrial) diastolic mitral annular velocity; e', early diastolic mitral annular velocity; E/e',. ratio of peak early mitral inflow velocity to early diastolic mitral annular velocity; IVSD, Interventricular septal end diastole; LVEF, left ventricular ejection fraction; LVIDS, Left ventricular internal diameter end systole; LVIDd, Left ventricular internal diameter end diastole; LVPWd, Left ventricular posterior wall end diastole; MV, mitral valve.

4. Discussion

This prospective cohort study focuses on cardiovascular effects after BNT162b2 mRNA vaccination. Immunization against COVID-19 infection using mRNA-based vaccines is a new technology [19]. On May 10, 2021, the US Food and Drug Administration (FDA) expanded the use of the Pfizer-BioNTech vaccine to include adolescents aged 12-15 years [20]. In the COVID-19 era, the risks of myocarditis after an mRNA vaccine injection, especially in male adolescents, has raised particular concerns. In July 2021, the CDC reported an association between COVID-19 mRNA vaccines and suspected cases of myocarditis and pericarditis. The incidence rate of myocarditis/pericarditis after mRNA COVID-19 vaccine was reported to be as low as 12.6 cases per million-second dose mRNA vaccines among those aged 12-39 years [8,14]. In contrast, our study found one case of myopericarditis, four cases of subclinical myocarditis, and two cases of pericarditis among 301 participants, but each case had mild symptoms. The incidence of myocarditis/pericarditis found in our study may be higher than the other studies due to the study protocol, which required determining baseline troponin-T, CK-MB, ECG and echocardiography before vaccination. Two retrospective studies from Israel [8,9] showed a slightly different incidence compared with CDC data, possibly resulting from different data collection

methods and different criteria for diagnosing myocarditis. Montgomery and colleagues reported on 23 male military personnel diagnosed with myocarditis after presenting with acute sudden onset of chest pain within 4 days after mRNA COVID-19 vaccine [21]. Another prospective study reported six males who were hospitalized with suspected myocarditis, all shortly after a second dose of BNT162b2 mRNA COVID-19 vaccine [22].

Myocarditis associated with COVID-19 mRNA vaccination mainly occurs in male teenagers within 1 week post-vaccination, typically the second dose vaccination, with recovery of cardiac function within 1–5 weeks after hospitalization [8,12]. The mechanism is unknown, but may be related to the mRNA sequence that encodes for the spike protein of SARS-CoV-2, or the immune response following vaccination [17,23]. By contrast, the incidence of COVID-19-associated cardiac injury or myocarditis is much higher, estimated to be 100 times higher than mRNA COVID-19-related myocarditis [24,25]. Moreover, mRNA vaccine-related myocarditis is characterized by overall mild presentation and fa-vorable outcomes. In our study, chest pain was considered an alarming side effect after BNT162b2 mRNA vaccine injection. Although clinical symptoms spontaneously resolved rapidly in all patients, the potential for cardiac fibrosis vaccine-related myocarditis remains unknown. The long-term outcomes of COVID-19 vaccine have not been described, but in our study nearly 100% of patients with symptoms had recovered within 1–2 weeks, concordant with another study [17]. Long-term surveillance with follow-up cardiac imaging, especially cardiac MRI in patients with vaccine-related myocarditis, is required.

In this study, one patient who was admitted to the ICU Department with negative PCR for COVID-19, was diagnosed with myopericarditis after mRNA COVID-19 vaccines, and showed abnormalities in cardiac enzymes (troponin-T, CK-MB), ECG, echocardiography and cardiac MRI. As our patient remained clinically stable, endomyocardial biopsy was not indicated during hospitalization. He was treated with Ibuprofen for 2 weeks without guideline-directed medical therapy for heart failure because his imaging showed normal LVEF. All patients with subclinical myocarditis had elevated troponin-T without CK-MB elevation; troponin-T level was also highly sensitive for screening myocarditis after vaccination. Two patients who were diagnosed with pericarditis had normal troponin-T levels, but generally raised c-reactive protein (CRP) or erythrocyte sedimentation rate (ESR). All seven patients with elevated biomarker levels or positive lab assessments showed normal left ventricular ejection fraction (LVEF), and only three patients had minimal pericardial effusion. Conventional echocardiography may not be the ideal diagnostic tool in suspected vaccine-induced myocarditis because of its mild clinical symptoms; conventional echocardiography appeared normal in these patients. The speckle tracking echocardiography (STE) strain and strain rate parameters are useful diagnostic measures with high sensitivity for early detection of subclinical ventricular dysfunction [26], and cardiac MRI may be the best way to confirm a diagnosis of myocarditis in the majority of cases. In this study, the disease course was mild in all of our patients with cardiac symptoms; they were treated with Ibuprofen for 2 weeks and cardiac enzymes returned to normal after 1–2 weeks of outpatient treatment. Myocarditis may have more severe clinical manifestations requiring inotropic drug or mechanical support; however, one patient with myopericarditis in our study follow-up with cMRI at 5 months after vaccination showed complete recovery and no scar. Overall, COVID-19 mRNA vaccination has an extremely favorable outcome and should be recommended for adolescents.

This study had some limitations. Due to the national Thai vaccination campaign against the COVID-19 pandemic, the government urgently declared the timing for the first mRNA COVID-19 vaccine dose, so there was limited time for EC to process the first dose; however, myocarditis/ pericarditis was more common in the second mRNA COVID-19 vaccination dose. Our study included some participants with subclinical myocarditis presenting without symptom other than elevated troponin-T. It was necessary to request parental permission for blood testing at Day 14, which may have limited participation.

Strengths: This is the first prospective study in Thailand during the national campaign of vaccination against the COVID-19 pandemic for adolescents. The strengths of our study include its prospective design employing serial cardiac enzyme, ECG, and echocardiography measurements at three separate visits (baseline, Day 3, and Day 7). Two cardiologists at different institutions worked together to confirm the diagnoses of myocarditis, myopericarditis and pericarditis. Another strength of this study is that participants and parents were able to contact the principal investigators directly online or by telephone for consultation and immediate treatment.

5. Conclusions

Clinically suspected myocarditis is temporarily associated with the BNT162b2 mRNA COVID-19 vaccine in a small proportion of adolescent patients. Chest pain is an alarming symptom in patients receiving BNT162b2 mRNA COVID-19 vaccination, especially a second dose of BNT162b2. We found the risk of these symptoms to be not as low as reported elsewhere, but in all cases, symptoms were mild with full recovery within 14 days.

Authors' contributions: Conceptualization, C.M., S.M., P.C., A.P., and W.P.; Data curation, C.M., S.M., P.C., A.P.; Formal analysis, C.M., S.M., W.D.; Funding acquisition, C.M.; Investigation, C.M.; Methodology, C.M., S.M., W.P., A.P.; Project administration, C.M.; Validation, C.M., S.M., W.D.; Writing-Original draft, C.M., S.M.; Writing-review and editing, C.M., S.M., P.C., A.P., and W.P. All authors have read and agreed to published version of the manuscript.

Ethical approval: The study design was approved by the Ethics Committee of the Faculty of Tropical Medicine, Mahidol University (Certificate No. MUTM 2021-068-01). Written informed consent was obtained from patients before enrolment into the study.

Funding: This study received partial funding from the Department of Clinical Tropical Diseases, Mahidol University. The funders had no role in the study design, data collection and analysis, decision to publish, or preparation of the manuscript.

Conflicts of Interest: The authors declare no conflict of interest.

Acknowledgments: We thank all participants who participated in this study. We would like to thank Kong Thabbok Upatham Changkol Kho So Tho Bo School and Wachirathamsatit School for enrollment process team and support. We thank Roche for providing reagents. We give special thanks for funding provided by the Department of Clinical Tropical Medicine, Mahidol University. Special thanks to Professor Punnee Pitisuttitham who provided valuable advice. We also offer sincere thanks to Ms. Benjaluck Phonrat for much-valued advice. We give special thanks to Mr. Paul Adams for his valuable advice. Special thanks to Khun Arun Huntrap for her team contributions and support. We thank John Daniel from Edanz (www.edanz.com/ac) for editing a draft of this manuscript.

References

- Skowronski DM, De Serres G. Safety and Efficacy of the BNT162b2 mRNA Covid-19 Vaccine. N Engl J Med. 2021;384(16):1576-77.
- 2. Walsh EE, Frenck Jk Rw, Falsey AR, Kitchin N, Absalon J, Gurtman A, et al. Safety and Immunogenicity of two RNA-based COVID-19 Vaccine Candidates. N Engl J Med. 2020;383:2439-50.
- Oliver SE, Gargano JW, Marin M, Wallace M, Curran KG, Chamberland M, et al. The Advisory Committee on Immunization Practice's Interim Recommendation for use Pfizer-BioNTech COVID-19 vaccine – United states, December 2020. MMWR Morb Mortal Wkly Rep. 2020;69:1922-4.
- 4. Faix DJ, Gordon DM, Perry LN, Raymond-Loher I, Tati N, Lin G, et al. Prospective safety surveillance study of ACAM2000 smallpox vaccine in deploying military personnel. Vaccine. 2020;38(46):7323-30.
- 5. Muthukumar A, Narasimhan M, Li QZ, Mahimainathan L, Hitto I, Fuda F, et al. In-Depth Evaluation of a Case of Presumed Myocarditis After the Second Dose of COVID-19 mRNA Vaccine. Circulation. 2021;144(6):487-98.
- 6. Tschöpe C, Ammirati E, Bozkurt B, Caforio ALP, Cooper LT, Felix SB, et al. Myocarditis and inflammatory cardiomyopathy: current evidence and future directions. Nat Rev Cardiol. 2021;18(3):169-193.
- 7. Fairweather D, Cooper LT Jr, Blauwet LA. Sex and gender differences in myocarditis and dilated cardiomyopathy. Curr Probl Cardiol. 2013;38(1):7-46.
- 8. Witberg G, Barda N, Hoss S, Richter I, Wiessman M, Aviv Y, Grinberg T, Auster O, Dagan N, Balicer RD, Kornowski R. Myocarditis after Covid-19 Vaccination in a Large Health Care Organization. N Engl J Med. 2021;385(23):2132-39.
- 9. Mevorach D, Anis E, Cedar N, Bromberg M, Haas EJ, Nadir E, et al. Myocarditis after BNT162b2 mRNA Vaccine against Covid-19 in Israel. N Engl J Med. 2021;385(23):2140-49.

- Gargano JW, Wallace M, Hadler SC, Langley G, Su JR, Oster ME, et al. Use of mRNA COVID-19 Vaccine After Reports of Myocarditis Among Vaccine Recipients: Update from the Advisory Committee on Immunization Practices-United States, June 2021. MMWR Morb Mortal Wkly Rep. 2021;70(27):977-82.
- 11. Caforio AL, Pankuweit S, Arbustini E, Basso C, Gimeno-Blanes J, Felix SB, et al.; European Society of Cardiology Working Group on Myocardial and Pericardial Diseases. Current state of knowledge on aetiology, diagnosis, management, and therapy of myocarditis: a position statement of the European Society of Cardiology Working Group on Myocardial and Pericardial Diseases. Eur Heart J. 2013;34(33):2636-48, 2648a-2648d.
- 12. Su JR, McNeil MM, Welsh KJ, Marquez PL, Ng C, Yan M, Cano MV. Myopericarditis After vaccination, Vaccine Adverse Event Reporting System (VAERS), 1990-2018. Vaccine. 2021;39:839-45.
- Shimabukuro TT, Nguyen M, Martin D, DeStefano F. Safety monitoring in the Vaccine Adverse Event Reporting System (VAERS). Vaccine. 2015;33(36):4398-05. Centers for Disease Control and Prevention (CDC). Advisory Committee on Immunization Practices (ACIP). Coronavirus disease 2019 (COVID-19) vaccines. Accessed January 23, 2022. https://www.cdc.gov/vaccines/acip/meetings/slides-2021-10. html
- 14. Kuntz J, Crane B, Weinmann S, Naleway AL; Vaccine Safety Datalink Investigator Team. Myocarditis and pericarditis are rare following live viral vaccinations in adults. Vaccine. 2018;36(12):1524-27.
- 15. Bautista García J, Peña Ortega P, Bonilla Fernández JA, Cárdenes León A, Ramírez Burgos L, Caballero Dorta E. Acute myocarditis after administration of the BNT162b2 vaccine against COVID-19. Rev Esp Cardiol (Engl Ed). 2021;74(9): 812-14.
- 16. Bozkurt B, Kamat I, Hotez Pj. Myocarditis with COVID-19 mRNA vaccines. Circulation. 2021;144:471-84.
- 17. Jeet Kaur R, Dutta S, Charan J, Bhardwaj P, Tandon A, Yadav D, et al. Cardiovascular Adverse Events Reported from COVID-19 Vaccines: A Study Based on WHO Database. Int J Gen Med. 2021;14:3909-27.
- Pardi N, Hogan MJ, Porter FW, Weissman D. mRNA vaccines a new era in vaccinology. Nat Rev Drug Discov. 2018;17(4):261-79.
- 19. US food and Drug Administration. Coronavirus (COVID-19) Update: FDA Authorizes Pfizer-BioNTech COVID-19 Vaccine for Emergency Use in Adolescents in Another Importance Action in Flight Against Pandemic. Silver Spring, MD: US food and Drug Administration, 2021.
- 20. Montgomery J, Ryan M, Engler R, Hoffman D, McClenathan B, Collins L, et al. Myocarditis Following Immunization With mRNA COVID-19 Vaccines in Members of the US Military. JAMA Cardiol. 2021;6(10):1202–06.
- 21. Abu Mouch S, Roguin A, Hellou E, Ishai A, Shoshan U, Mahamid L, et al. Myocarditis following COVID-19 mRNA vaccination. Vaccine. 2021;39(29):3790-93.
- 22. Chilamakuri R, Agarwal S. COVID-19: Characteristics and Therapeutics. Cells. 2021;10(2):206.
- 23. Aikawa T, Takagi H, Ishikawa K, Kuno T. Myocardial injury characterized by elevated cardiac troponin and in-hospital mortality of COVID-19: An insight from a meta-analysis. J Med Virol. 2021;93(1):51-5.
- 24. Maiese A, Frati P, Del Duca F, Santoro P, Manetti AC, La Russa R, et al. Myocardial pathology in COVID-19 associated cardiac injury: a systematic review. Diagnostics (Basel). 2021;11(9):1647.
- 25. Hsiao JF, Koshino Y, Bonnichsen CR, Yu Y, Miller FA Jr, Pellikka PA, Cooper LT Jr, Villarraga HR. Speckle tracking echocardiography in acute myocarditis. Int J Cardiovasc Imaging. 2013;29(2):275-84.